FIG. 1

WO 03/102920

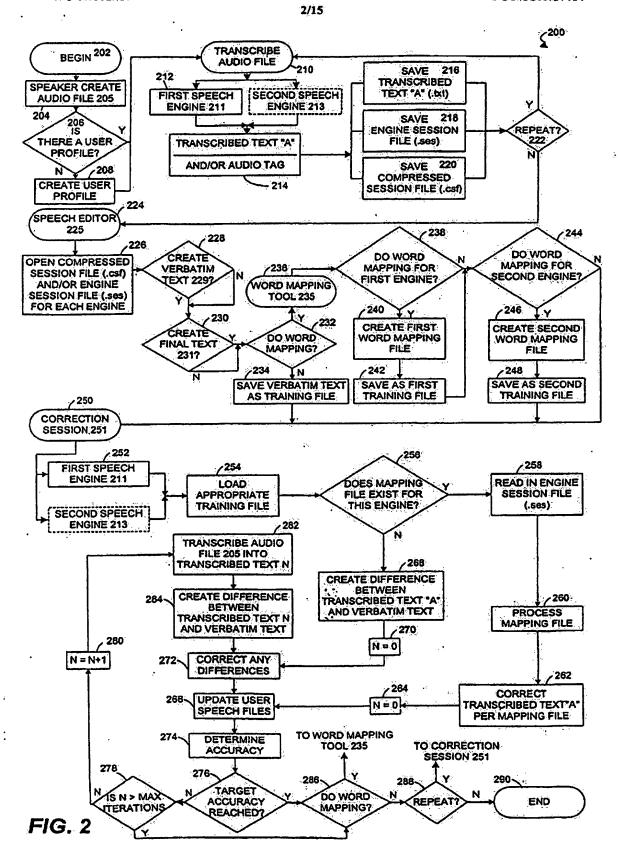

3/15

O 0 정 (E Save Comment Correct the errors in each utterance then press forward to continue to the ☐Auto Find Keyword Report Text End Text Priority Route ₹ Matches R The Visual Studio installation wizard will finstall the latest The Visual Studio installation wizard will install the latest The visual studio in isolation was it will install latest Toaster your isolation was at once the latest Differences Compare and Correct - Mode: Differences Report Verbatim Document Play Text B Subject r Verbalim Text Option Tools Source Texts - Report Text -Load Next App Text A View -**₽** Ω 306 308

4/15



		 		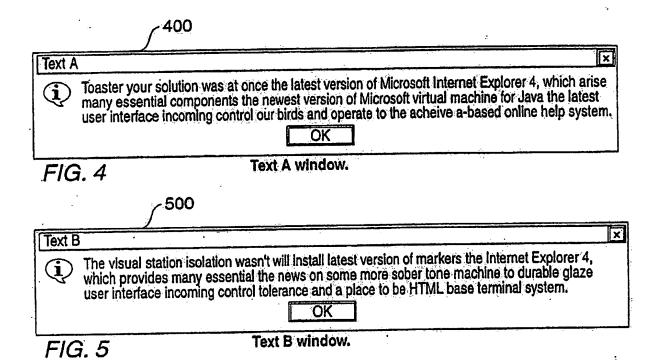 <u> </u>														一
×		☐Verbatim Text - 100.00% Accuracy ☐☐☐☑	和	Just and lateral History: pneumonia.	Referring physician: Doctor Smith.	Hart died as mildly enlarged. There are prominent barking of the locked Laura Lund fields. Finding and neighbors back to residual and Loma or scaring. The right line is clear. There is	no evidence to for underlining tumor. And the tunnel now it may add degenerative changes are the spine and shoulders. Fallout South and lateral and 46 weeks if it lights to.	Impression: no definite evidence for active in London.	☐Final Text ☐ ☐ ☐ ☐ ☐ ☐ ☐ ☐ ☐ ☐ ☐ ☐ ☐ ☐ ☐ ☐ ☐ ☐ ☐	w e 8 b 5	Just and lateral	History: pneumonia.	Referring physician: Doctor Smith.	Hart died as midty enlarged. There are prominent barking of the locked Laura Lund fields. Finding and neighbors back to	resoural and Loma of scaring. The right line is deal. There is no evidence to for underlining tumor. And the tunnel now it may add degenerative changes are the spine and shoulders.	Falfout South and lateral and 46 weeks if it fights to.	Impression: no definite evidence for active in London.	Mickey Language: 1033 Vocab: LS English Voc
600 TwoEnginesLoaded	File Edit View Options Tools Window Help	Secondary Transcribed Text //////	w 1 1 1 1 1 1 1 1 1 1 1 1 1 1 1 1 1 1 1	Chest and lateral 610 604	Referring physician; Thatcher Smith.	Heart size is midly enlarged. There are prominent marking of the left lower lung fields. Findings may represent residual preumonia or scaming. The right lung is clear. There is no	evidence for underfining tumor. Incidental note is made and degenerative changes are the spine in shelters. Follow-up chest and lateral and 46 weeks is advised.	Impression: no definite evidence for actve pneumonia.	☐ Transcribed Text	M 1 8 8 M 1 1 1 1 1 1 1 1 1	Just and lateral	History: an amnonia.	Referring physician: doctors met.	Hart died as midty enlarged. There are prominent barking of the locked Laura Lund fields. Finding and neighbors back to	residual and Loma or scarring. The nght line is clear. There is no evidence to for underlining tumor. And the tunnel now it may add decenerative chances are the spine and shoulders.	Fallout South and lateral and 46 weeks if it fits to.	Impression: no definite evidence for actve in London.	(2VII.] [1] [1] U] UserID: 00000002 Author: Mickey

WO 03/102920

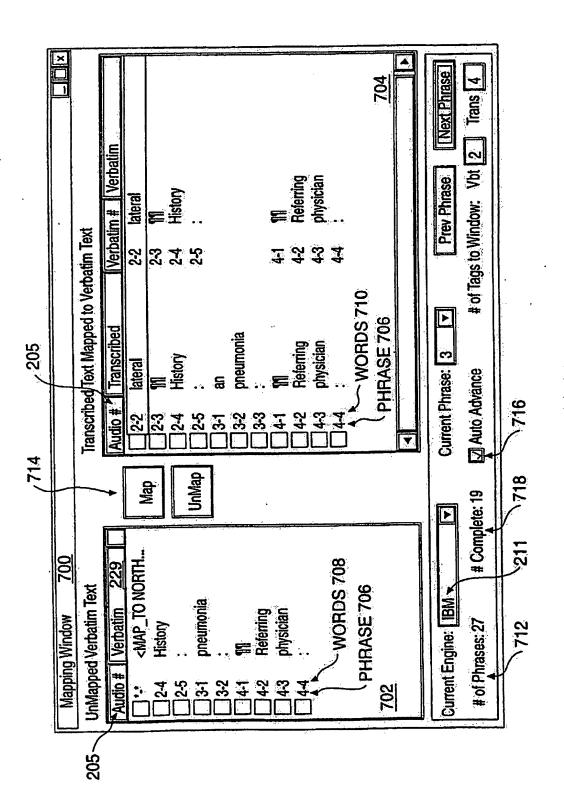

FIG. 7

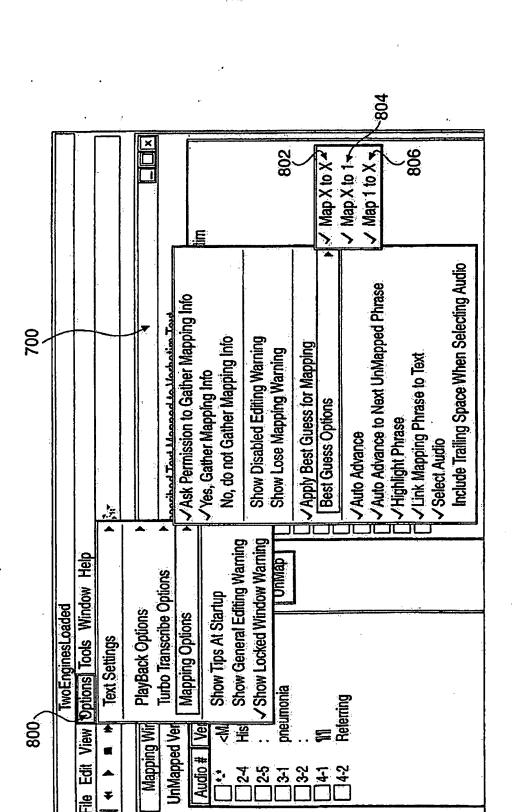

FIG. 8

		C Tenscribed Text (CSUSA, Session, 18m3.cs) 98.82% Accuracy	14 to 16 to	Just and Alexal	History (an emmorth).	Reisining physikian, doctors met.	Hart died as midy enlarged. There are prominent banking of the bedred Laura Lund Belds. Finding and neighbors back to residual and Lorna or scaring. The digit line is clear, There is no evidence to for undefining Lunos. And the turnel now it may add degenerative changes are the spice and shouldess.	Failtrut South and between and 46 weeks If it its to.	209		Victor Construction	Releating physician Doctor Smith.	Not died as midy enlarged. There are prominent building of the bocked Leura Lund fields. Andling and	regiments that to restout and Lorna of statimen, the fight the states to the state of the state of the states of the states of the states of the states and the defect. The states of the states and the defect. The states of the	Impression to definite evidence for active in London.		ion construction of the Co	0 ₽ Ø D ♥	History/preumonia.	Referring physician Doctor Smith.	Hard dest as mathy entarged. There are provident banking of the focted Laura Lund fielbs. Finding and mitghbors best to existe and Lonna or scaring. The right like is of existence to for underfung tumor. And the furmed new it may add degenerables changes are the spins and shouldness. Fallont South and Eleval and 46 weets if it flights to.	Impressions no definite evidence to active in Landon.	UHI HR Words account Ander Hater Debte Language et le PeachDebus Wordset 14:16-2001
) 9006	File Edi Viser Options Tools Window Help	bing Waxbar	Transcribed Text Mapped to Verbatim Text	Verbatin Audio Transcribed	C. AMAP_TO NORTH. Map 22 tateral 2-2 tateral 2-3 vi	Indian Cost Hotory 2-4	quomand XX		Car Parkin 43 Physician Car	702	Curent Engine: [BM/8 [7] Curent Phrase [3 [7] [Prev Phrase [MRIT Phrase]]	# Complete: 26 G Auto Advance # of Tags to Window: Vtn [2]	☐Secondary Transcribed Fed (CSUSA, Session, Dragon-1.cs) -54.12% Accuracy	14 18 18 14 18 18 18 18 18 18 18 18 18 18 18 18 18	History Elimabran.	Reteiring physician. Thatcher Sinth.		restand preumonia of examing. The gold using its clear, there is no enterince for uncoming turno, incocertain from the lands and dependently decided to the spine in stabilizar. Follow-up others and bland and 60 weeks is			Hard di Dealth De tun	sauduj	

()

10/516374

PCT/US03/17414

PROCESS 1000

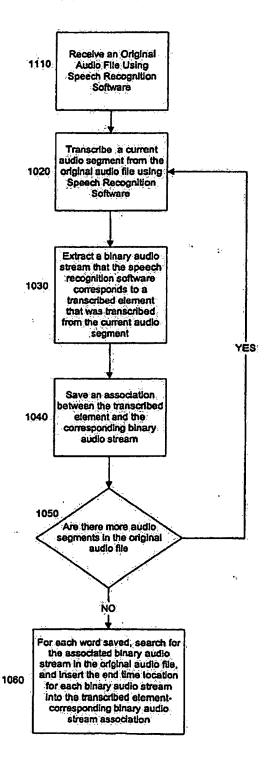

FIG. 10

FIG. 11

: <u>__</u> J.



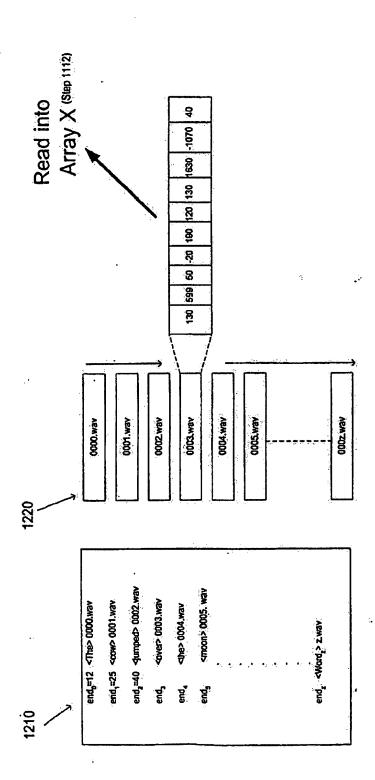

10 10a



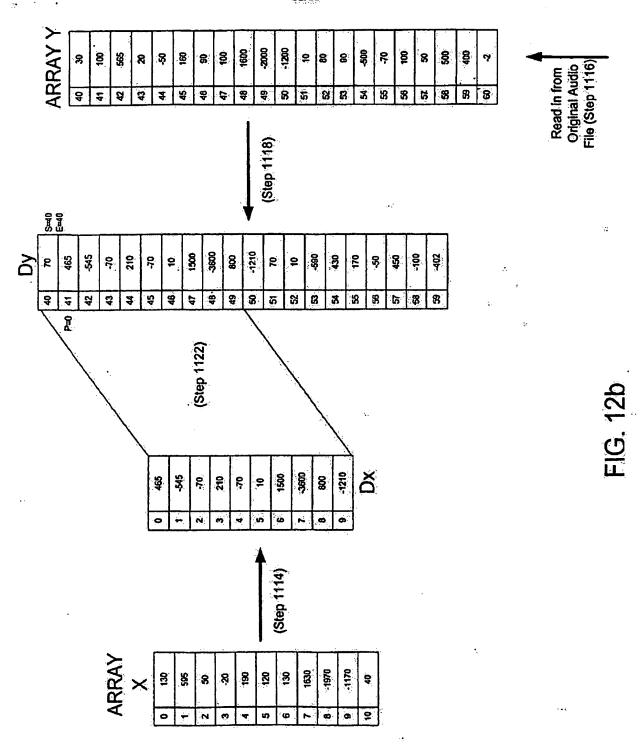

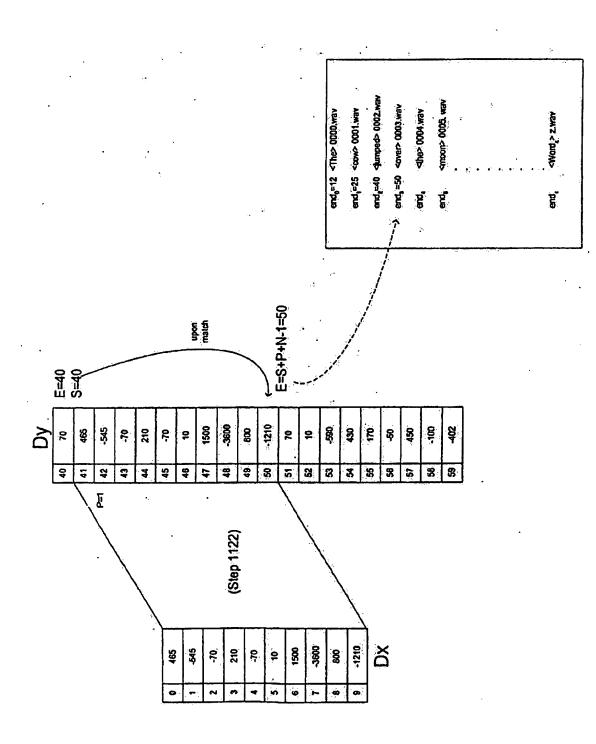

FIG. 12c

10/516374

MAL IN SAME

PCT/US03/17414

WO 03/102920

14/15

1304

Minister of the control of the contr

Progress toward personal health records will accelerate with increased uppercase internet use. When patients can build only and manage their personal health records, continuity of care will improve the second managing their health and their health information. Some or 150 (transmission) from

Frankahen

around femiliar interfaces. For example, uppercase health ON See P. I

Forums

Fig. 13

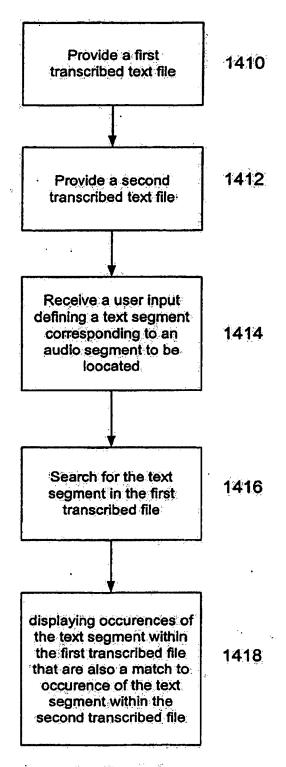

FIG. 14